



The Heart of Companion Care  
[www.cvcavets.com](http://www.cvcavets.com)  
3312 West Cary Street  
Richmond, VA 23221  
Phone 804-497-8940 Fax 804-497-8941

### Medical Record

Client: Patterson, Conner	Patient number: 140052	Exam date: 04/19/2010
Patient name: Conner	Species: Canine	Breed: Labrador Retriever
Phone: [REDACTED]	Sex: Male	Age: 1 years
Weight: 91.2 lbs	oz = 41.4 kg	
Referring Veterinarian:		
Examining Veterinarian: Jess Weidman, DVM, DACVIM (Cardiology)		

### Visit Summary:

Heart Rate: 80 bpm  
History: OFA screening, no clinical signs  
Physical Exam Findings: BAR, mm: pink, normal CRT, IIR: 80, regular rhythm, no murmur heard, normal lungs, strong pulses

### Echocardiographic Findings

**Echo:** normal LA, normal LV size and function, normal LVOT, normal RA, normal appearing TV, mild TR, no TS, normal RV, normal RVOT

### Comments

Conner has mild tricuspid regurgitation on echocardiogram. The tricuspid valve appears normal on 2-D and the right heart is normal size. With these findings, Conner would be placed in the OFA equivocal category.



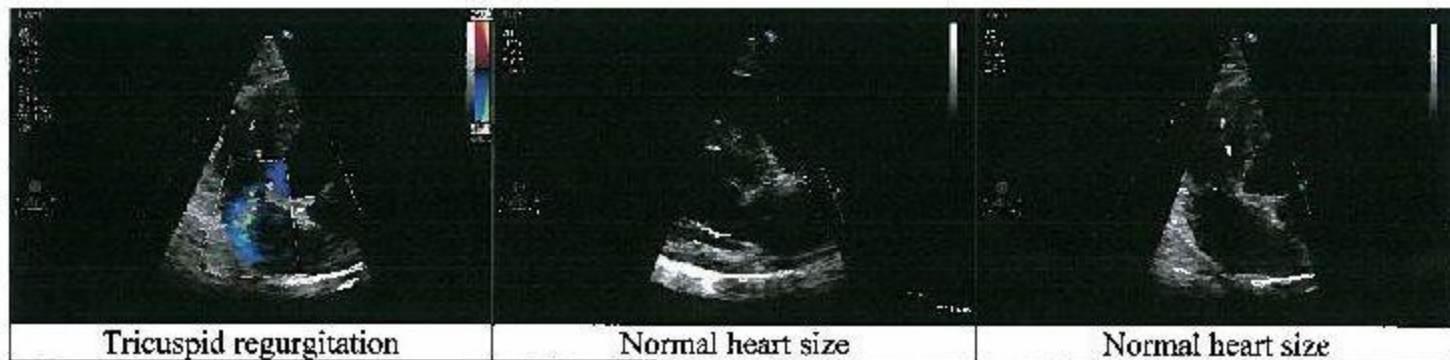

### Diagnosis

Mild tricuspid valve regurgitation  
Overall normal tricuspid valve structure, no tricuspid stenosis, normal right heart size

Electronically signed by Jess Weidman, DVM, DACVIM (Cardiology)

Echocardiographic Report